OUTBREAK OF TYPE C BOTULISM IN AQUATIC BIRDS ON THE NAHUEL HUAPI LAKE AND NATIONAL PARK AREA, ARGENTINA

NATALIA G ROSCIANO^{1,*}, COSSA NATALIA A^{2,3}, MARÍA ISABEL FARACE⁴, VALERIA OJEDA¹ AND SUSANA SEIJAS⁵

¹ Instituto de Investigaciones en Biodiversidad y Medio Ambiente, Consejo Nacional de Investigaciones Científicas y Técnicas, Universidad Nacional del Comahue (INIBIOMA – CONICET - UNCo), Quintral 1250, 8400 San Carlos de Bariloche, Rio Negro, Argentina. ² Departamento de Ecología, Genética y Evolución & Instituto de Ecología, Genética y Evolución de Buenos Aires (IEGEBA-CO-NICET), Facultad de Ciencias Exactas y Naturales, Universidad de Buenos Aires, Pabellón II Ciudad Universitaria, 1428 Ciudad Autónoma de Buenos Aires, Argentina.

³ Programa Patagonia, Aves Argentinas, Matheu 1245, 1249 Ciudad Autónoma de Buenos Aires, Argentina.

⁴ Servicio de Bacteriología Sanitaria. Instituto Nacional de Enfermedades Infecciosas ANLIS Dr. Carlos Malbrán, Av. Velez Sarfield 563, 1281 Ciudad Autónoma de Buenos Aires, Argentina.

⁵Adminisitración de Parques Nacionales, Departamento de Conservación y Educación Ambiental, San Martín 24, Intendencia Parque Nacional Nahuel Huapi, 8400 San Carlos de Bariloche, Rio Negro, Argentina.

*natirosciano@yahoo.com

ABSTRACT.- An outbreak of avian botulism type C occurred at the Kelp Gull (*Larus dominicanus*) colonies located at the Nahuel Huapi National Park and lake area in Argentina, at the end of the breeding season, during austral summer 2020. While conducting fieldwork, birds were observed with paralysis of the lower and upper limbs, and dead birds were found in a sitting down position with no signs of having been attacked. We collected blood and tissue samples from eight Kelp Gulls and one Ashy-headed Goose (*Chloephaga policephala*) for toxicological analysis. One sample of Ashy-headed Goose resulted positive for botulinum toxin type C. Diseases like botulism are usually lethal for wildlife and have important effects on bird populations. Though the impact on the Kelp Gull colonies did not seem to be of great concern (~2.3% of the population affected), specific research into the source of the toxin and the initiating conditions are required to understand the potential threats to the environment and to different bird populations that live in this area. This would be key for aquatic bird species such as the Ashy-headed and the Upland Goose (*C. picta*), both considered threatened in Argentina.

KEY WORDS: Chloephaga poliocephala, Clostridium botulinum, Larus dominicanus, Nahuel Huapi lake, outbreak.

RESUMEN.- BROTE DE BOTULISMO TIPO C EN AVES ACUÁTICAS DEL LAGO NAHUEL HUAPI Y ÁREA DEL PARQUE NACIONAL, ARGENTINA. Un brote de botulismo tipo C ocurrió en la zona lacustre del Parque Nacional Nahuel Huapi en Argentina al final de la temporada reproductiva durante el verano austral del 2020 en las colonias de Gaviota Cocinera (*Larus dominicanus*). Mientras se realizaban tareas de campo, se observaron aves con parálisis de los miembros inferiores y superiores y aves muertas en posición sentada sin signos de haber sido atacadas. Recolectamos muestras de sangre y tejidos de ocho Gaviotas Gocineras y un Cauquén Real (*Chloephaga poliocephala*) para análisis toxicológicos. Una de las muestras de Cauquén Real resultó positiva para botulismo de tipo C. Enfermedades como el botulismo son consideradas letales para la fauna silvestre y tienen importantes efectos en las poblaciones de aves. Aunque el impacto registrado en las colonias de Gaviota Cocinera no fue de gran preocupación (~2.3% de la población afectada), se requieren estudios específicos que permitan detectar la fuente de la toxina y las condiciones iniciales, para poder entender las posibles amenazas al ambiente y a las diferentes poblaciones de aves que habitan en el área. Esto será clave para especies acuáticas como el Cauquén Real y el Cauquén Común (*C. picta*), ambas consideradas como amenazado en Argentina.

PALABRAS CLAVE: Chloephaga poliocephala, Clostridium botulinum, Larus dominicanus, lago Nahuel Huapi, brote.

Received 13 November 2020, accepted 9 February 2021 Associate Editor: David Canal

Avian botulism is a common cause of death for waterbirds worldwide. It occurs when the neurotoxin produced by the bacterium *Clostridium botulinum* is ingested. Under anaerobic conditions, the presence of suitable nutrients, and favorable temperature, the botulinal toxin (neurotoxin) is synthesized and released (Brand et al. 1983). There are eight types of botulinal toxins, named from A to G, and among them, type C is the one that most often affects birds (Rocke and Bollinger 2008). This neurotoxin produces a general flaccid paralysis by interfering with acetylcholine release at the neuromuscular junction, affecting skeletal muscles, usually the wings first, and progressively affecting the lower limbs and neck (Neimanis et al. 2007). Large outbreaks of type C botulism have been documented in gulls (Macdonald and Standring 1978, Gophen et al. 1991, Neimanis et al. 2007) and in other aquatic species such as grebes, ducks,

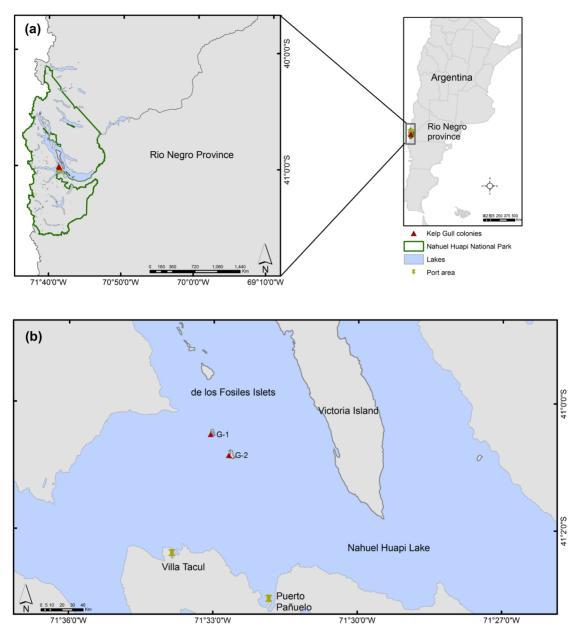

ROSCIANO ET AL.

Figure 1. (a) Map and location of the Nahuel Huapi National Park, encompassing the Nahuel Huapi lake, on the west of Rio Negro province, in Patagonia Argentina. (b) The red triangles indicate the location of the Kelp Gull colonies on the Nahuel Huapi lake, where the botulism outbreak occurred.

herons, shorebirds, geese, coots (Baldone et al. 2006, Shin et al. 2010, Defilippo et al. 2013, Włodarczyk et al. 2014), and also mammals such as coypus (Defilippo et al. 2013).

Here, we describe the first confirmed outbreak of avian botulism in two islands located at the Nahuel Huapi lake (Nahuel Huapi National Park, Rio Negro province, Argentina), where Kelp Gulls (*Larus dominicanus*) breed (Fig. 1).

The Nahuel Huapi lake, located in northwestern Patagonia, is one of the largest (ca. 560 $\rm km^2)$ and

deepest (~ 400 m) lakes of Argentina. The lake is within the Nahuel Huapi National Park (> 700 000 ha). It is an oligotrophic lake with a large shoreline that alternates between rocky and sandy coasts. There is little aquatic vegetation and the forest usually extends to the shoreline. The city of San Carlos de Bariloche and other small towns are found along its coastline. The temperature in the area fluctuates between -2°C in winter and 23°C in summer (Paruelo et al. 1998, Mermoz et al. 2000). Many water birds inhabit the area (53 species from nine families), some of which also breed in the area, such as the Ashy-headed Goose (*Chloephaga poliocephala*), the Flying Steamer Duck (*Tachyeres patachonicus*), the Red-gartered and the White-wiged Coot (*Fulica armillata* and *F. leucop-tera*), and the Great and Silvery Grebes (*Podiceps major* and *P. occipitalis*), and ducks from the Anatidae family (Ojeda et al. 2016). The Kelp Gull also nests in some of the islands found in the lake (Frixione et al. 2012, N. Rosciano pers. obs.).

During the breeding season of 2019-2020, we were conducting fieldwork at the Kelp Gull colonies (Fig. 1). On 17 January 2020, when most chicks had fledged, we found several adult gull carcasses in the colony, nine of them on ventral recumbency and with green stained ventral feathers. We also observed two adult gulls sitting on the ground, unable to stand or fly even when we approached them, and two juveniles of Ashy-headed Goose with difficulties to walk, stumbling themselves and using their wings to move forward when approached.

Based on the clinical presentation and previous experience of one of the authors (S. Seijas), a botulism outbreak was suspected. On January 27 2020, we organized fieldwork to collect samples for toxicological analysis. By that time, the sick birds were dead and new birds were found sick. We collected blood from six Kelp Gulls showing clinical signs and pieces of intestine from three Kelp Gulls and one Ashy-headed Goose fresh carcass (following Uhart and Zaccagnini 1999, Villar et al. 1999).

All samples were kept refrigerated in the field in a portable cooler until arrival at the laboratory. Plasma and red blood cells were separated (5 minutes, 4000 rpm, 10°C) and preserved in a -20°C freezer. All samples were analyzed at the *Servicio de Bacteriología Sanitaria (SBS) – Instituto Nacional de Enfermedades Infecciosas ANLIS Dr. C. Malbrán.* From the total of nine birds sampled (eight gulls and one goose), only six were suitable to perform the toxicological tests (three blood and three intestine samples); the other three were discarded because there was not enough volume or the quality was not appropriate for the analysis.

The plasma fractions of the collected blood were used to detect the presence of botulinum toxin by direct inoculation on albino mice (18-20 g), following the technique described by Villar et al. (1999). Feces were extracted from the collected intestine samples and cultured in Tarozzi medium (BBL Cooked Meat Medium – BD) at 37°C for 5 days; then centrifuged and filtered (millipore filter 0.45 µm) and inoculated to albino mice (18-20 g). One out of six samples resulted positive for botulinum toxin type C (the Ashy-headed Goose lower intestine tissue).

Five individuals of Kelp Gull and one individual of Ashy-headed Goose with clinical signs were captured for rehabilitation. They were treated symptomatically with fluids, assisted feeding and supported care. Only one Kelp Gull and the Ashy-headed Goose recovered after a period of 4 days; both were returned to the colony on 5 February. During this new visit to the colony, we found seven adults of Kelp Gull with similar clinical signs as in January. Further visits to the colony were not possible that summer due to logistic constraints.

During each of the visits to the colony, we made field interventions to manage the spread of the outbreak by collecting carcasses in different stages of decomposition and burying the larvae dropped from the carcasses after collection to prevent other birds scavenging on them; later, back in land, we incinerated the carcasses as pathologic waste (Reed and Rocke 1992).

Overall, during the outbreak (approximately 20 days since the first birds with symptoms were found to the last day we attended the colonies), a total of 12 adults and three juvenile Kelp Gulls were alive and with clinical symptoms, while 22 adults and two juvenile Kelp Gulls were found dead. These numbers represent approximately 2.5% of the adult and 1.4% of the juvenile Kelp Gulls' population accounted for in the colonies during that summer. In addition, on the same islands, we found a total of three juvenile geese with clinical signs and the carcasses of two adult Ashy-headed Goose.

Diagnosis of botulism was based on clinical evidence and confirmed by the demonstration of toxin in the feces of affected birds. The clinical signs observed in the birds during the sampling period and the positive result for botulism type C supports the diagnosis of avian botulism type C in the Ashy-headed Goose and the Kelp Gulls. An epidemiological link was assumed for all birds that presented similar symptoms, and therefore it was presupposed that they were also affected by the same toxin since all the birds co-existed at the same place and time with the bird that was diagnosed positive.

Clinical signs of affected geese and gulls were consistent with those described in literature (e.g. Neimanis et al. 2007). Affected birds displayed a range of progressively flaccid paralysis, with mildly affected birds incapable of flight, but able to stand and run, while moderately affected birds were in sternal recumbency with drooping wings. With the exception of moribund birds which were dull and poorly responsive, all birds were alert, responsive, and aggressive and had mobile heads. Staining of the ventral feathers with green feces was frequent.

This is the first confirmed case of botulism, caused by a type C botulinum toxin, in the Nahuel Huapi lake and the National Park area. It represents an important finding for the study area since previous cases of birds showing similar symptoms were observed in other lakes of the region in summer 2019: three Ashy-headed Goose and three Black-faced Ibis (*Theristicus melanopis*) in Gutierrez, Correntoso and Guillelmo lakes. For all these individuals it was not possible to confirm the presence of a toxin (S. Seijas, unpublished data).

Birds affected by botulism may have low amounts of toxin in their blood and thus this disease may not be detectable. Therefore, it is advisable to test a large number of birds with different degrees of the condition (Rocke and Bollinger 2008). In other studies, the toxin was detected by serum inoculation in mice in the range of 50-70% (Neimanis et al. 2007 and references therein). Additionally, other tissue proved to be good for toxin detection (e.g. Rose 1934) and, in our case, the intestine samples allowed us to extract the feces and to culture them to detect the presence of the toxin. The level of sensitivity of the toxin detection in mouse inoculation is also highly specific and it is not sensitive to low levels of toxin that are often present in clinically affected birds. Therefore, with the small sample size we had in this study, there were small chances of obtaining a positive result.

The reasons for the reported outbreak, as well as its extension, remain unknown. The source of infection usually occurs in aquatic environments, when favorable conditions such as high temperatures and anaerobiosis induce *C. botulinum* bacteria to produce toxic spores (Rocke and Bollinger 2008). The spores can be found in freshwater habitat, sediments, aquatic invertebrates, mollusks, and crustaceans, but also in certain vertebrates' tissues (e.g. bacteria colonize the intestinal tract of individuals; Reed and Rocke 1992, Latorre 2010). Outbreak detection coincided with a period of maximum temperatures recorded during that summer in the Nahuel Huapi lake area (maximum average: 23°C) and also with the lowest water levels of the lake in the season. Water ponds on the island may be a suitable environment and source for toxigenesis. Deposition and accumulation in these ponds of carcasses of small aquatic or terrestrial invertebrates that held the toxin within the bacterial cells may have acted as the source of the outbreak (Wobeser 2007). Although other birds may have been exposed to the toxin in different areas of the Nahuel Huapi lake system, once the outbreak began, possibly the carcasses of affected birds became an important source of toxin through larvae and other scavenging invertebrates (Reed and Rocke 1992, Wobeser 1997). The colonial habits of Kelp Gulls, combined with their generalist and opportunistic foraging behaviors, may have favored an rapid spread of the toxin, thus affecting an important number of birds (Macdonald and Standring 1978, Gophen et al. 1991, Neimanis et al. 2007).

Diseases such as botulism are usually lethal for wildlife and have significant effects on bird populations. The extent of the outbreak reported here remains unknown, but the impact on the Kelp Gull colony did not seem to be of great concern (~2.3% of the population), compared to events reported in other areas of the world (Macdonald and Standring 1978, Gophen et al. 1991, Neimanis et al. 2007, Veloso Soares 2014). However, specific research on the source of the toxin and on the initiating conditions of these outbreaks would be of great importance to understand the potential threats to the environment and to different bird populations that live in the study site (Neimanis et al. 2007, Shin et al. 2010, Defilippo et al. 2013). This would be key in the Nahuel Huapi National Park area, since aquatic birds such as the Ashy-headed and the Upland Goose (Chloephaga picta) are both considered as threatened species in Argentina (MADyS and AA 2017). Early detection of potential outbreaks can trigger protocols for carcass management and adequate sampling methodology across different areas of the lake. It is important to highlight that the botulinal neurotoxin type C affects only birds and it is not toxigenic for humans (Rocke and Bollinger 2008). However, future outbreaks should not be overlooked, since the accumulation of intoxicated carcasses near water supplies and coastal areas can lead to contamination and could affect many species. This is important for the Nahuel Huapi lake and National Park areas that are intensively visited by tourists and residents for recreational activities, especially during warm summer days.

Finally, we recommend the implementation of regular monitoring programs for these colonies to control potential outbreaks (e.g., collecting and incinerating or burying carcasses that may be the source of contamination found at the colonies to prevent other animals from accessing the toxin) and to record the impact on the bird population. These actions will be key to understanding the ecological factors associated with this kind of outbreaks in the Nahuel Huapi lake and National Park area, while mitigating their consequences on the ecosystem, particularly on waterbirds.

ACKNOWLEDGMENTS

We appreciate the help from J. Nielsen, J. Miranda and E. Margarido from the Conservation Department of the Nahuel Huapi National Park, who responded with celerity to the logistic needs presented during the outbreak. Dr. S. Barandarian and vet. M. Ibañez Molina for providing contacts and technical support. Vet. M. Wainer for assistance in the birds' rehabilitation process. Universidad Nacional del Comahue (CRUB-UNComa) provided the boat for transport to the islands, and N. de la Cruz and S. Dominik provided the mooring. CAU-CAU Company contributed financially to the project. This research was conducted under permit #1588 from the National Park, and the outbreak was managed under the Nahuel Huapi National Park Emergency Contingency Plan, file EX - 2020 -08461368-APN-DGA#APNAC. We thank A. Quaglia, M. Saggesse, an anonymous reviewer and the associate editor D. Canal for their valuable comments and suggestions that helped improve the manuscript.

LITERATURE CITED

- BALDONE V, FUCHS L, FORT M, TITTARELLI F AND GIMENEZ H (2006) Botulismo Aviar en una población de aves en la provincia de La Pampa, Argentina. *Sitio Argentino de Producción Animal* 90:182-189
- BRAND C, DUNCAN RM, GARROW SP, OLSON D AND SCHUMANN LE (1983) Waterbird mortality from botulism type E in Lake Michigan: an update. *Wilson Bulletin* 95:269-275
- DEFILIPPO F, LUPPI A, MAIOLI G, MARZI D, FONTANA MC, PAOLI F, BONILAURI P, DOTTORI M AND MERIALDI G (2013) Outbreak of type C botulism in birds and mammals in the Emilia Romagna region, Northern Italy. *Journal of Wildlife Diseases* 49:1042-1046
- FRIXIONE MG, CASAUX R, VILLANUEVA C AND ALARCÓN PAE (2012) A recently established Kelp Gull colony in

a freshwater environment supported by an inland refuse dump in Patagonia. *Emu* 112:174-178

- GOPHEN M, COHEN A, GRINBERG K, POKAMUNSKI S, NILI E, WY-NNE D, YAWETZ A, DOTAN A, ZOOKIRIMON Z, BENISHLOMO M AND ORTENBERG Z (1991) Implications of botulism outbreaks in gulls (*Larus ridibundus*) on the Watershed Management of Lake Kinneret (Israel). *Environmental Toxicology and Water Quality* 6:77-84
- LATORRE D (2010) Implementación de un método diagnóstico para el botulismo aviar y su aplicación para confirmar esta enfermedad en aves silvestres acuáticas con signología clínica. Undergraduate Thesis, Universidad de Chile, Santiago de Chile
- MADyS and AA (MINISTERIO DE AMBIENTE Y DESARROLLO SUSTENTABLE Y AVES ARGENTINA) (2017) *Categorización de las Aves de la Argentina*. Informe del Ministerio de Ambiente y Desarrollo Sustentable de la Nación y de Aves Argentinas, edición electrónica, Buenos Aires (URL:https://avesargentinas.org.ar/sites/ default/files/Ca-tegorizacion-de-aves-de-la-Argentina.pdf)
- MACDONALD JW AND STANDRING KT (1978) An outbreak of botulism in gulls on the Firth of Forth, Scotland. *Biological Conservation* 14:149-155
- MERMOZ M, UBEDA C, GRIGERA D, BRION C, MARTIN C, BIAN-CHI E AND H PLANAS (2000) *El Parque Nacional Nahuel Huapi: sus características ecológicas y estado de conservación*. Administración de Parques Nacionales, San Carlos de Bariloche
- NEIMANIS A, GAVIER-WIDÉN D, LEIGHTON F, BOLLINGER T, ROC-KE T AND MÖNER T (2007) An outbreak of type C botulism in Herring Gulls (*Larus argentatus*) in Southeastern Sweden. *Journal of Wildlife Diseases* 43:327-336
- OJEDA V, CERÓN G, IPPI S, TREJO A AND ÚBEDA C (2016) Inventario y estado de conservación de la fauna de los Parques Nacionales Lanín, Nahuel Huapi, Lago Puelo y Los Alerces. Informe Final de Consultoría APN. Universidad Nacional del Comahue, San Carlos de Bariloche
- PARUELO JM, BELTRAN A, JOBBAGY E, SALA OE AND GOLLUSCIO RA (1998) The climate of Patagonia: General patterns and controls on biotic processes. *Ecología Austral* 8:85-101
- REED TM AND ROCKE TE (1992) The role of avian carcasses in botulism epizootics. *Wildlife Society Bulletin* 20:175-182
- ROCKE TE AND BOLLINGER TK (2007) Avian Botulism. Pp 377-416 in: THOMAS NJ, HUNTER DB AND ATKINSON CT (eds) *Infectious Diseases of Wild Birds*. Blackwell Publishers, Ames
- Rose AL (1934) Enzootic botulism amongst wild birds. Australian Veterinary Journal 10:175-177
- SHIN NR, BYUN SH, CHUN JH, SHIN JH, KIM YJ, KIM JH, RHIE GE, CHUNG HM, MO IP AND YOO CK (2010) An outbreak

of Type C Botulism in Waterbirds: Incheon, Korea. Journal of Wildlife Diseases 46:912-917

- UHART M AND ZACCAGNINI ME (1999) Manual de procedimientos operativos estandarizados de campo para documentar incidentes de mortandad de fauna silvestre en agroecosistemas. Instituto Nacional de Tecnología Agropecuaria, Buenos Aires
- VELOSO SOARES SP (2014) Paretic syndrome in gulls (Lariedae) in the south of Portugal. Masters thesis, Universidade de Lisboa, Lisboa
- VILLAR RG, SHAPIRO RL, BUSTO S., RIVA-POSSE C., VERDEJO G., FARACE MI, ROSETTI F, SAN JUAN JA, JULIA CM, BECHER

J, MASLANKA SE AND SWERDLOW DL (1999) Outbreak of type A botulism and development of a botulism surveillance and antitoxin release system in Argentina. *JAMA* 281:1334-1338

- WLODARCZYK R, MINIAS P, KUKIER E, GRENDA T, SMIETANKA K AND JANISZEWSKI T (2014) The first case of a major avian Type C botulism outbreak in Poland. *Avian Diseases* 58:488-490
- WOBESER G (1997) Avian Botulism Another perspective. *Journal of Wildlife Diseases* 33:181-186
- WOBESER GA (2007) Disease in wild animals: investigation and management. 2nd ed. Springer, Berlin